

症例：4か月、男児

主訴：左眼瞼下垂

現病歴：

妊娠歴・出産歴に異常なし。

生直後より左開眼しにくく1カ月時に精査のため当院小児神経内科を紹介受診となる。

経過観察していたが改善なく、神経系のスクリーニングおよびHorner症候群をきたすような腫瘍の除外のためMRIを施行することとなった。



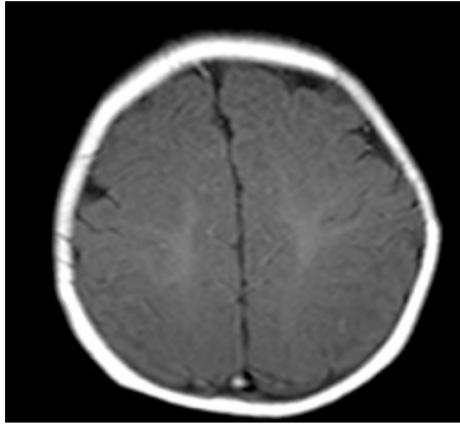

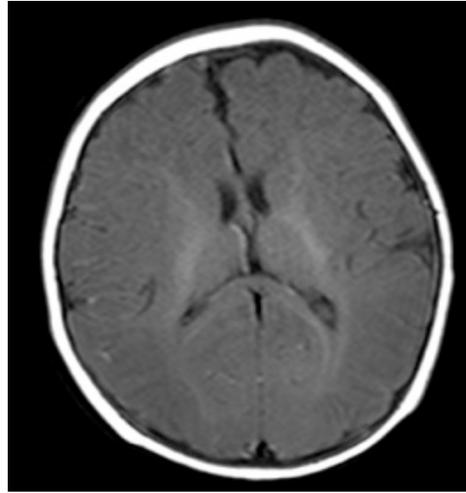

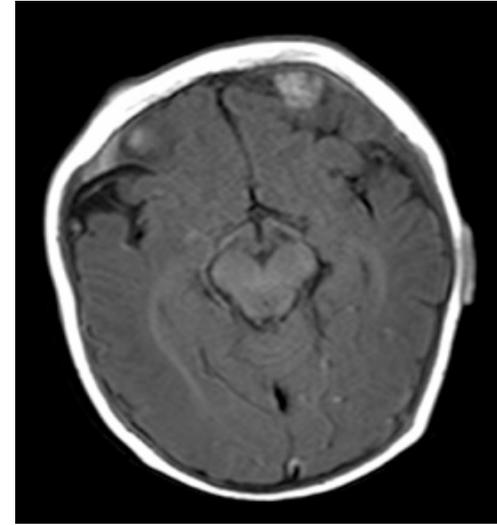

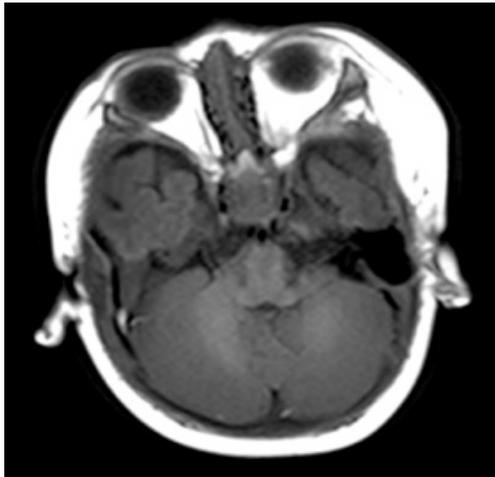

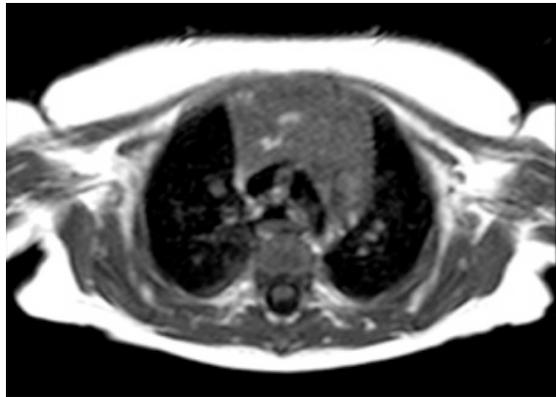

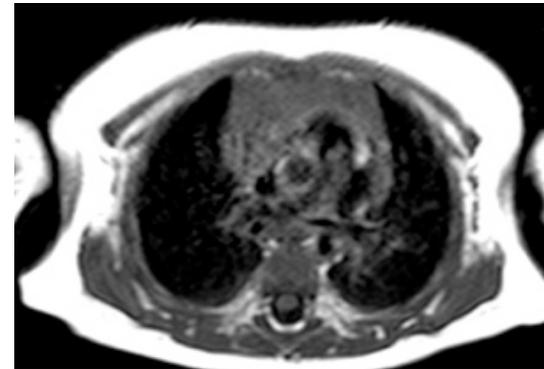

T1強調横断像



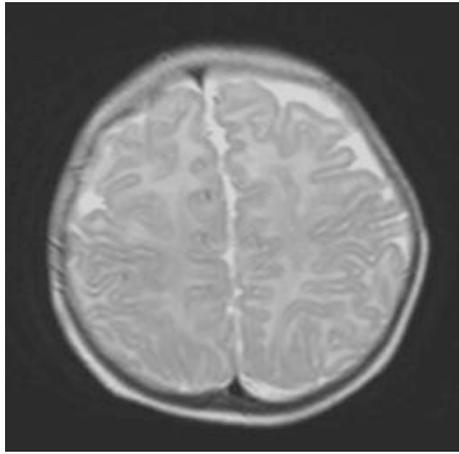

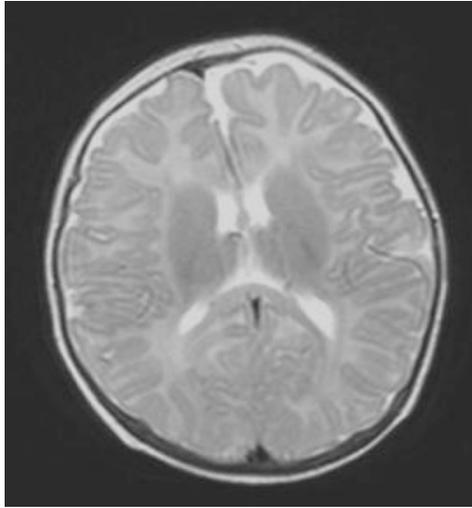

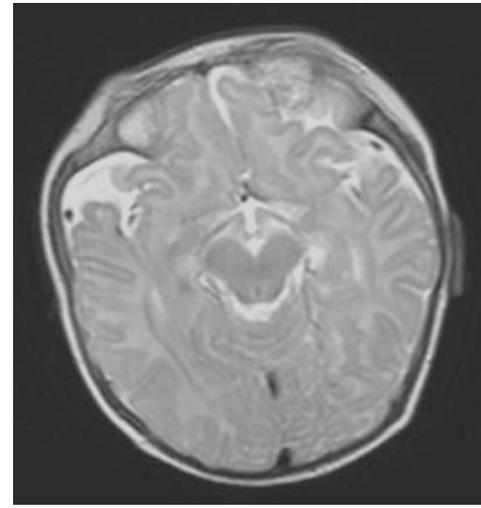

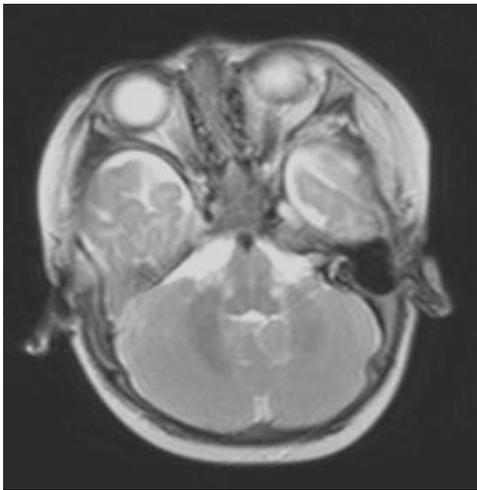

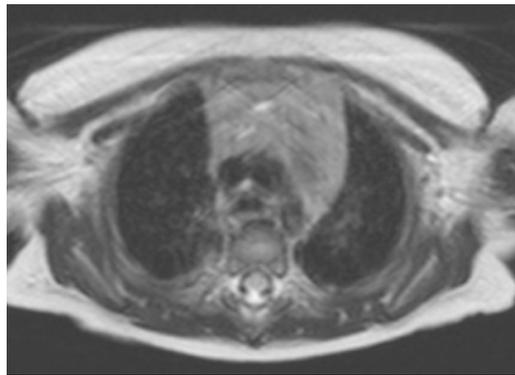

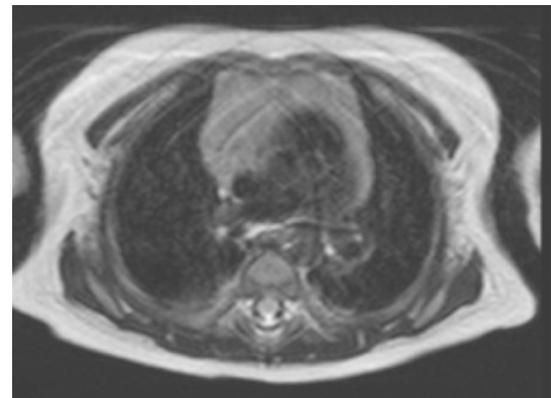

T2強調横断像